

Supporting Guinea Pig Dental Health in Practice



Don't forget the hay for
dental health!

Identifying good dental health

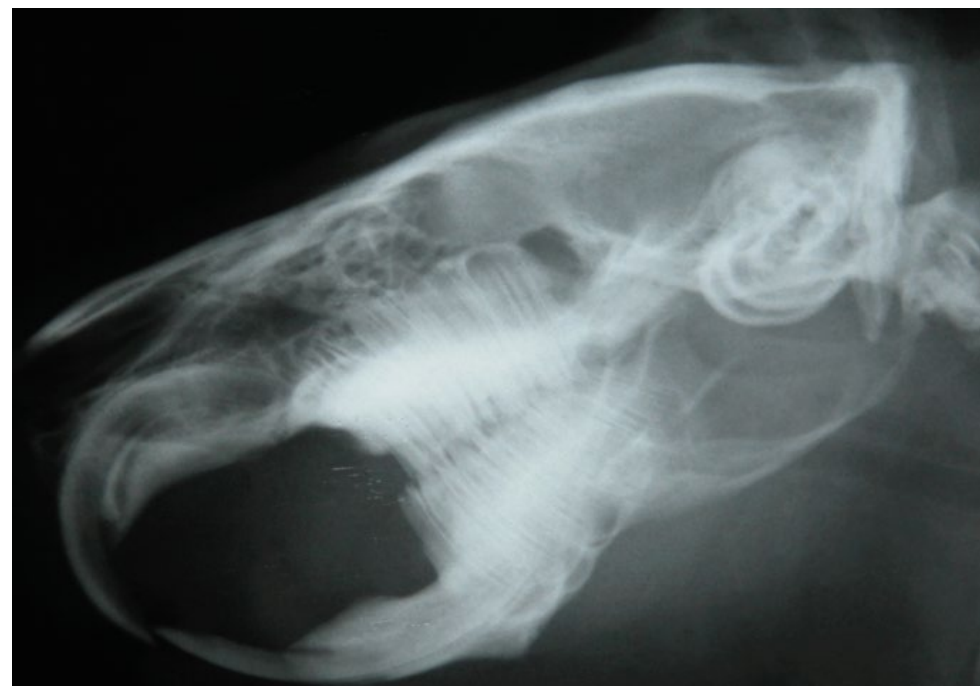

Normal latero-lateral skull radiograph showing molars engaged; incisors with a gap, but at correct angles. There is no evidence of molar spurs or of tooth elongation or root overgrowth.



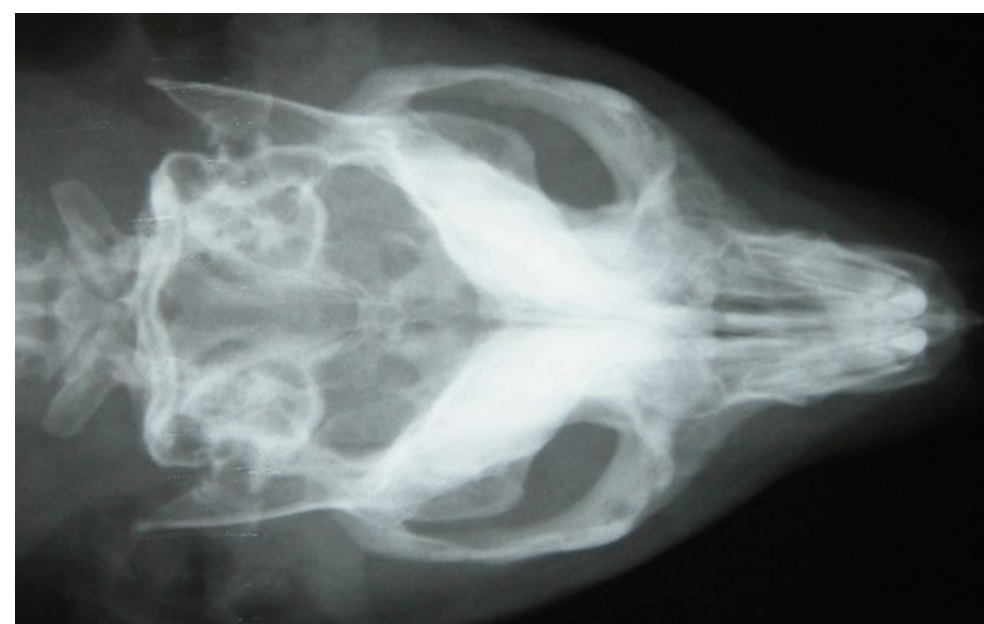

Dorso-ventral view of the same normal guinea pig.

Identifying dental disease



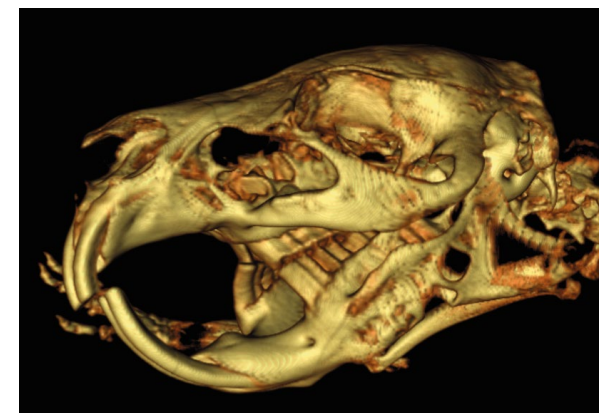

Moderate

3D CT reconstruction shows root elongation and some penetration of the mandibular cortex



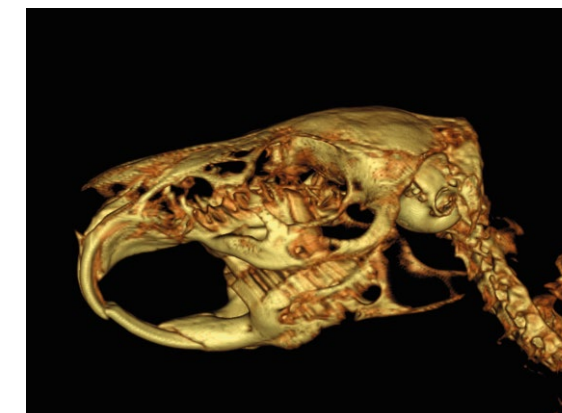

Severe

The incisors are now elongated and engaging at the same time as the molars; incisors are losing their normal chisel-shape and meeting "end on". Molar roots are elongated and penetrating bone cortices

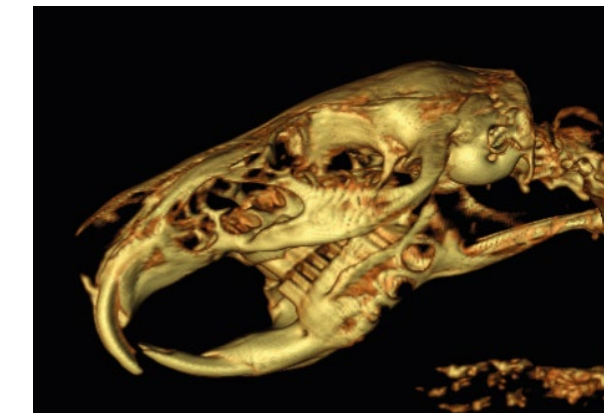

More severe

Further molar root elongation and bone cortex penetration



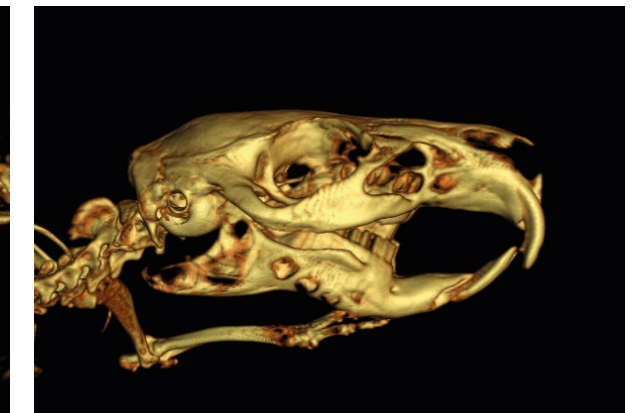

Dental Therapy



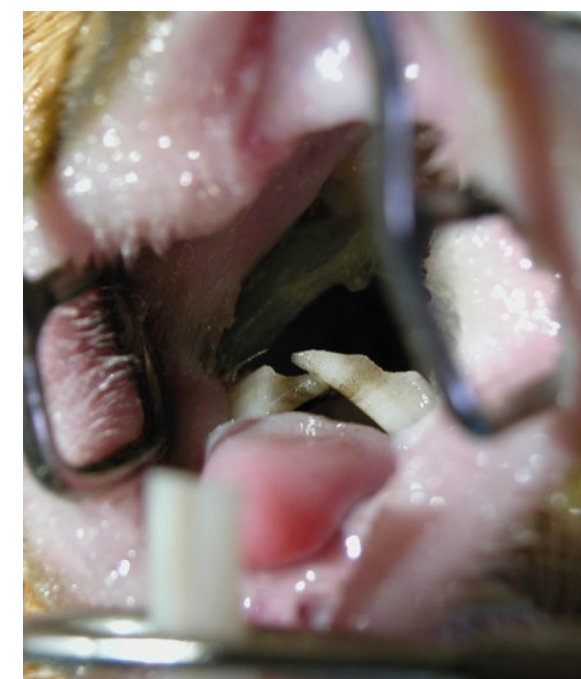

Overgrowth of molars leading to bridging over the tongue and difficulty prehending food, chewing and swallowing.



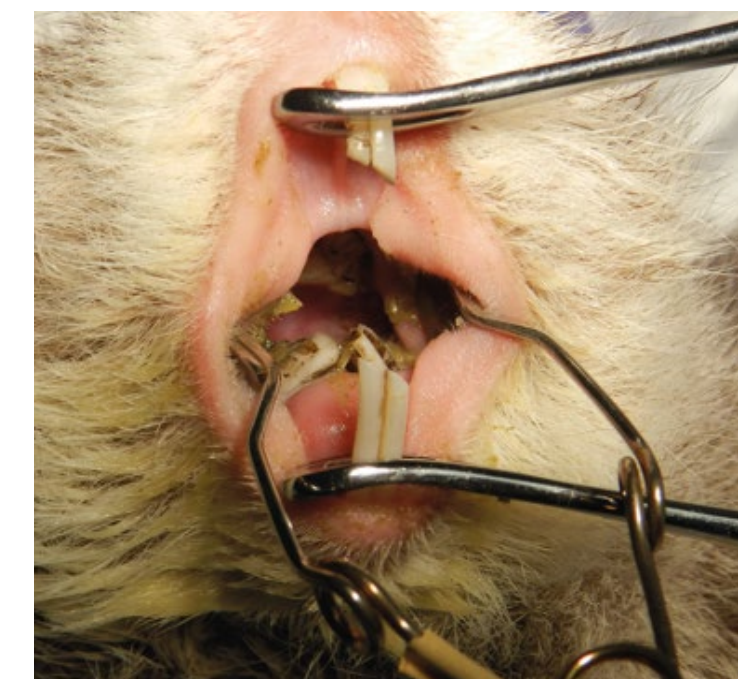

Molar bridging as picture left. In this case the incisors are meeting on the slant. This shows uneven chewing and is a major clue on examination that there is either molar dental disease or temporo-mandibular joint disease or ear disease.

GPAW Supporters:



Photo Credit John Chitty BVetMed CertZooMed MRCVS

